



LABORATORY DIAGNOSIS OF ENCEPHALITOOZONOSIS IN PET RABBITS

Encephalitozoonosis is caused by a spore-forming, single-celled, obligate intracellular protozoa parasite belonging to the phylum Microspora, genus Microsporidia. *Encephalitozoon cuniculi* lacks many typical organelles, such as mitochondria and Golgi apparatus, and it may be more closely related to fungi than to protozoa.

Infection has been reported in a wide range of animals (humans, rodents, foxes, monkeys, cats, dogs, sheep, horses, cattle, goats, pigs, llamas, snakes and birds), but clinical signs are most severe in rabbits, dogs, monkeys and guinea pigs. Three strains of *E. cuniculi* have been identified: strain I (rabbits and humans), strain II (rodents) and

strain III (dogs and humans). A direct zoonotic connection has never been identified between pet rabbits and human cases, but *E. cuniculi* strains of human origin can infect rabbits and are immunologically and molecularly identical to those isolated from rabbits. It is therefore likely that rabbits infected with *E. cuniculi* pose a zoonotic risk to immune compromised humans (e.g. HIV infection, immunosuppressive medications or undergoing organ transplantation). *E. cuniculi* is frequently encountered in farm and laboratory rabbits, but it is rare in wild rabbits in the UK. It is a newly emerging pathogen in pet rabbits with a seroprevalence of 52% reported in healthy pet rabbits in the UK.

The following text refers to pet rabbits only.

Not Risk Factors

- Husbandry
- Diet
- Breed
- Sex
- Body weight
- Vaccination status
- Health status
- Contact with *E. cuniculi* positive rabbits
- Preventive medicine routine

Potential Risk Factors

- Contact with urine
- Immune suppression
- Juvenile animals and neonates with immature immune systems and vertical transmission in utero

PATHOPHYSIOLOGY



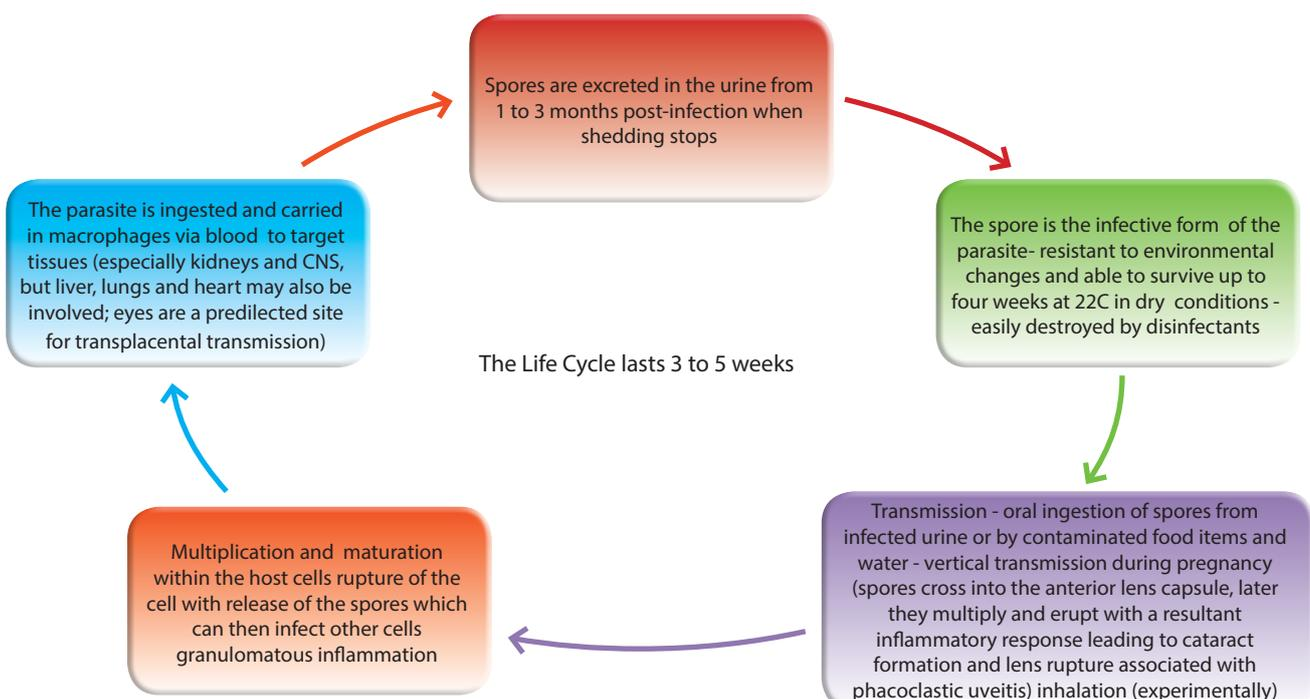

Disease forms range from no clinical signs to life-threatening.



DISEASE FORMS



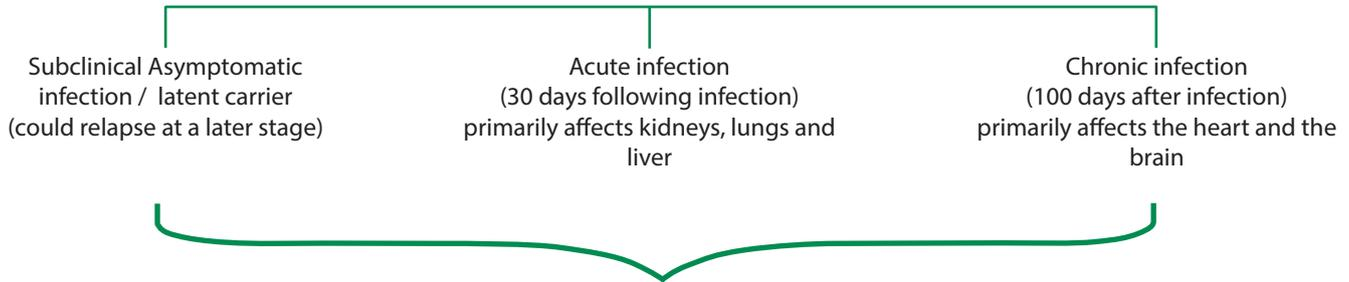

Dependant on the host / parasite relationship (e.g immune status, route of infection and the species and strain of parasite)

DIAGNOSIS

differential diagnoses

- Spinal fracture secondary to trauma
- Bacterial abscess and otitis media/interna (e.g. *Pasteurella* infection)
- Splay leg
- Lead toxicity
- Toxoplasmosis
- Listeriosis
- Heatstroke
- Viral infection (herpes simplex I)
- Degenerative CNS disease
- Neoplasia
- Parasites (Baylisascaris species causing cerebrospinal nematodiasis in the USA), Borna disease virus and rabies in rabbits that have recently travelled

Initial Database

- Full neurological examination
- Complete blood count (Anemia, Leucocytosis)
- Serum biochemistry (Azotemia, Hyperkalemia, Hyponatremia, increased AST & GLDH activities)
- Urinalysis (including cytology and culture)
- Radiography of the skull (rule in/out otitis media/interna)

Further Laboratory Testing

- Antibody assay tests
- PCR
- CSF cytology and protein concentration
- Intradermal skin tests
- Cultures of spores
- Special stains on urine samples
- Urinary protein : creatinine ratio
- Postmortem

No one laboratory test is able to provide a definitive diagnosis given the variable immune response resulting in differing antibody levels and spore excretion rates between individual rabbits. Often, a range of tests is required to rule out major differential diagnoses and to provide positive information that parasite infection is the likely cause. A presumptive rather than a definitive diagnosis may have to be made with prophylactic treatment being instituted. It is extremely important to keep in mind that concurrent disease is very common.

• Antibody assay tests

Despite many diagnostic methods, serological examination remains the most important tool for antemortem diagnosis of encephalitozoonosis.

Available techniques include immunofluorescence (e.g. IFA), ELISA assays and carbon immunoassays. The laboratories of the CVS

group offer semi-quantitative measurement of serum IgG (IFA) and IgG and IgM against *E. cuniculi* (IgG/IgM). IgG antibodies are a marker of exposure and can also support chronic infection. IgM antibodies reflect acute or reactivated infection or re-infection. The presence of the latter antibodies makes it a requirement to institute proper antimicrosporidial therapy.

Therefore, simultaneous testing of IgM and IgG could provide a better indication of the infective status of the affected rabbit.





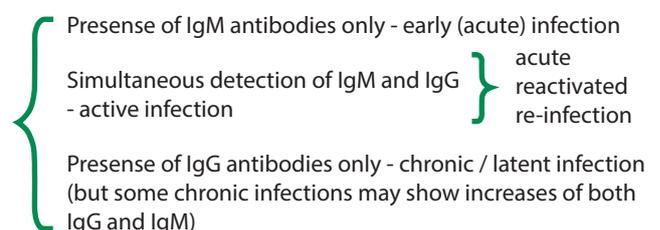

When a rabbit is first infected, IgG levels start to rise 2 weeks post-infection, peaking between 6 and 10 weeks, and at least 4 weeks before histopathological changes are visible in the kidney. Histopathological changes in the brain are generally seen much later, usually more than 8 weeks after antibodies are detectable. During the course of infection, IgM titres increase rapidly and then decrease, while IgG antibody levels remain elevated, sometimes for long periods. In some rabbits, however, both IgG and IgM remain elevated over the long term, which makes interpretation difficult.

There is wide variation in antibody response (from persistently high

antibody IgG levels for years even in the absence of clinical signs and others becoming seronegative soon after initial infection). The antibody response appears to depend on the level of exposure to spores. Furthermore, the severity of clinical signs does not appear to be related to how high antibody levels are in the blood.

Antibodies are passively transmitted from an infected dam to the offspring which can show antibodies until they are four weeks old. After maternal antibodies wane, they become susceptible to natural infection and, if infected, after an initial seronegative period, seroconversion occurs at between eight and ten weeks

IgG



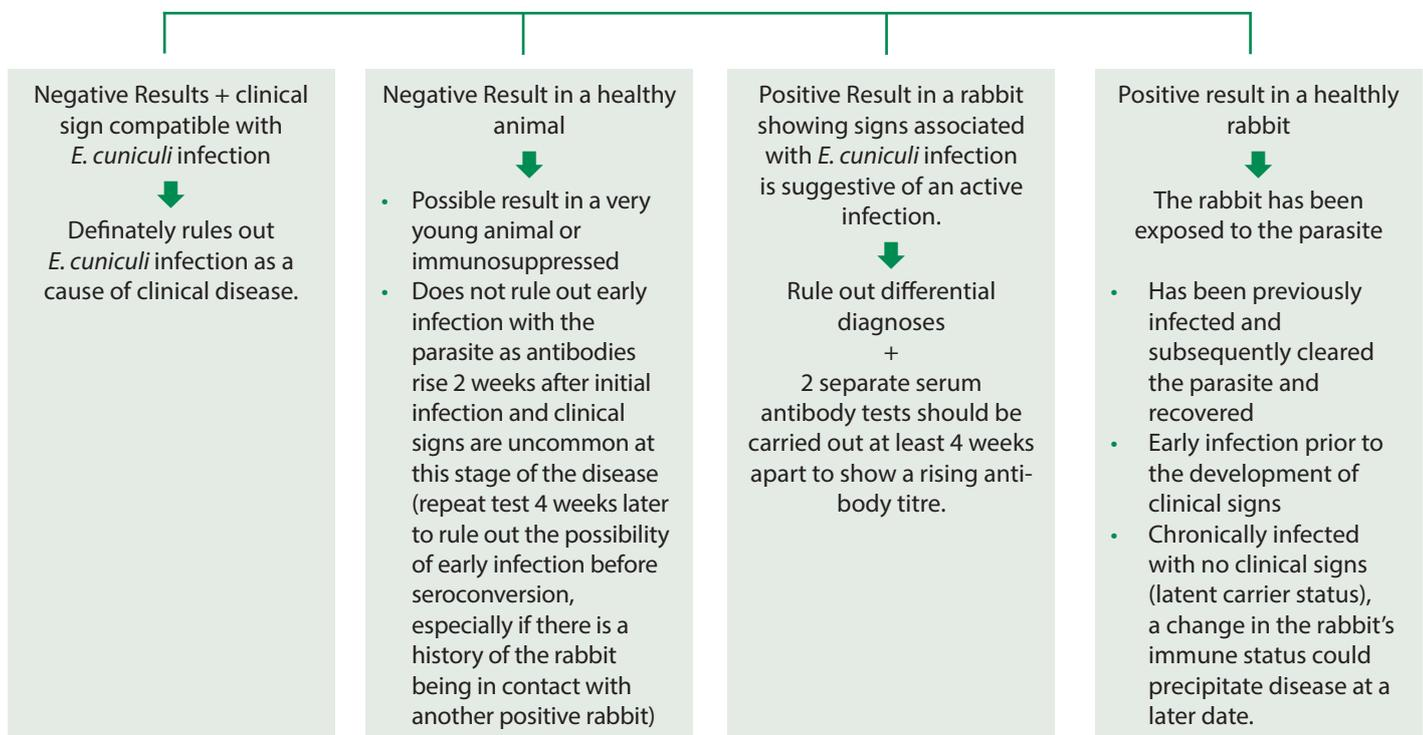

• PCR

This test is now commercially available in the UK for the detection of *E. cuniculi* DNA in rabbit cerebrospinal fluid and urine. The laboratories of the CVS group offer this test option too. The results of PCR testing are not necessarily correlated with the severity of

disease. This is an excellent diagnostic tool for the detection of parasite DNA in cases of phacoclastic uveitis (liquefied lens material or the intraocular mass) due to the higher spore concentration in lens material.

POSITIVE RESULT

- Confirms early infection
- More likely in cases presenting with renal disease (40% of cases have a positive result), it depends on whether the animal is excreting spores at the time of sampling from 3 to 5 weeks post-seroconversion and only sporadically (collection of urine over a three-day period increases the likelihood of spore excretion)
- Can occur in both symptomatic and asymptomatic rabbits - PCR cannot be used as a valid method for diagnosing clinical encephalitozoonosis

NEGATIVE RESULTS

- Does not rule out *E. cuniculi* infection
- More likely in chronic cases with neurological signs (10% of cases have a positive result)



- **CSF cytology and protein concentration**

Non-specific changes such as increased concentration of protein and lymphomonocytic pleocytosis have been shown in rabbits with neurological disorders caused by *E. cuniculi* infection. While this could support a clinical diagnosis of encephalitozoonosis, any other viral, immune-mediated or protozoan encephalitis and CNS lymphoma may induce the same cytological changes.

- **Intradermal skin tests**

These are no longer used.

- Culture of spores from urine or tissue samples on rabbit fibroblast monolayers.
- Urine samples centrifuged and examined for spores using modified trichrome stains, Gram stain, Giemsa or immunofluorescence.

These techniques are cheaper and more rapid than urine PCR, but they are less sensitive and they do not differentiate Microsporidial species

- **Urinary protein:creatinine ratio**

It cannot be used as a diagnostic test because it has been found not to vary between *E. cuniculi* positive and negative rabbits and seroconversion is not associated with azotemia or proteinuria in healthy pet rabbits.

- **Renal biopsy collected via laparoscopy**

It should provide a definitive diagnosis in cases presenting with renal disease from 9 weeks following infection.

- **Post-mortem**

Unfortunately, in most cases, a definitive diagnosis can only be reached at post-mortem because histopathology is required to conclusively identify the parasite or its spores. Lesions in the kidney and brain are usually found about four and eight weeks, respectively, after initial seroconversion. The parasite is often eliminated from the kidneys, but it persists for longer in the brain. Histopathology is the most sensitive and the only definitive test for *Encephalitozoon cuniculi*. This parasite appears as a Gram-positive, rod-shaped, refractile, intracytoplasmic structure.

REFERENCES

Jeklova E, Jekl V, Kovarcik K, et al. Usefulness of detection of specific IgM and IgG antibodies for diagnosis of clinical encephalitozoonosis in pet rabbits. *Veterinary parasitology*. 2010; 170: 143-148.

Mancinelli E. Treating encephalitozoonosis infection in domestic rabbits. *Veterinary Times*. 2012; May 21: 20-23.

Mayer J, Donnelly TM. Rabbits – Encephalitozoonosis. *Clinical Veterinary Advisor, Birds and Exotic Pets*. Elsevier; 2013: 371-374.

Keeble E. Encephalitozoonosis in rabbits – what we do and don't know. *In Practice*. 2011; 33: 426-435.

Finn Pathologists

Unit 3C & 3D Mayflower Way • Harleston • Norfolk • IP20 9EB

Tel: 01379 854180 • Fax: 01379 855598

email@finnpathologists.com www.finnpathologists.co.uk